

Cardiology and Angiology: An International Journal

9(1): 5-8, 2020; Article no.CA.53366 ISSN: 2347-520X, NLM ID: 101658392

Case Report: When Exercise Went Wrong

Heng Shee Kim^{1*}

¹Department of Cardiology, Sultanah Aminah Hospital, Johor Bahru, Johor, Malaysia.

Author's contribution

The sole author designed, analysed, interpreted and prepared the manuscript.

Article Information

DOI: 10.9734/CA/2020/v9i130124 <u>Editor(s):</u> (1) Professor, Stefano Omboni, Clinical Research Unit, Italian Institute of Telemedicine, Solbiate Arno, Italy. <u>Reviewers:</u> (1) Massimo Bolognesi, Italy. (2) Eduardo Carvalho de Arruda Veiga, University of São Paulo, Brazil. Complete Peer review History: <u>http://www.sdiarticle4.com/review-history/53366</u>

Case Study

Received 12 October 2019 Accepted 16 December 2019 Published 07 January 2020

ABSTRACT

Background: Exercise stress test (EST) is recommended as the first-line investigation in major guidelines. It believed as a safe procedure. However, there is unignorable complications include hospitalisation, acute myocardial infarction and sudden cardiac death.

Case Presentation: We describe a case of a 56-year-old male who underwent exercise stress test and complicated with hemodynamically unstable ventricular tachycardia. He was resuscitated and diagnosed with acute anterior ST-elevation myocardial infarction. Subsequent coronary angiogram showed severe two vessels disease.

Conclusion: This illustrates the importance to identify a cohort of high-risk patient pre-EST, along with proper supervision and well-staffed exercise stress test lab in order to provide appropriate lifesaving treatment.

Keywords: Exercise stress test; ventricular tachycardia; myocardial infarction; complication during exercise stress test.

1. INTRODUCTION

Exercise stress test (EST) is widely available and remained as a useful first-line investigation in evaluating chest pain for diagnostic and disease prognostication [1]. The sensitivity and specificity of EST reported around 45–50% and 85–90% [2]. Generally, EST is a safe procedure; however, the estimated risk of complications such as hospitalisation, acute myocardial infarction, or

*Corresponding author: E-mail: edwynkim@gmail.com;

sudden cardiac death during or immediately after an EST are $\leq 0.2\%$, 0.04% and 0.01%, respectively [3].

2. CASE DESCRIPTION

We are reporting a case of life-threatening complication during EST. A 56-year-old chronic

smoker male presented to a district hospital with chronic stable angina then underwent EST at a tertiary centre. His resting electrocardiogram (ECG) showed Q wave at the anterior lead with T wave inversion over lateral lead (Fig. 1a). During Stage II modified Bruce protocol EST, he complained of palpitation and chest heaviness. Unfortunately, directly after, he collapsed and

enter the second second second second	WWWWWWWWWWWWWWWWWW	
1	- 2 MMMMMypp Manna MMMMMMMMMMMMMMMMMMMMMMMMMMMMMMM	hi
Tomber day of the family	- THINN WANNAM HARAAAAAAAAAAAAAAAAAAAAAAAAAAAAAAAAAA	" in mining have had a
Fig_1a	Fig. TBMMMMMMMMMMMMMMMMMMMMMMMMMMMMMMMMMMMM	"Fig.1c

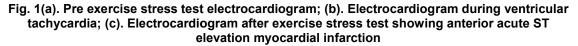

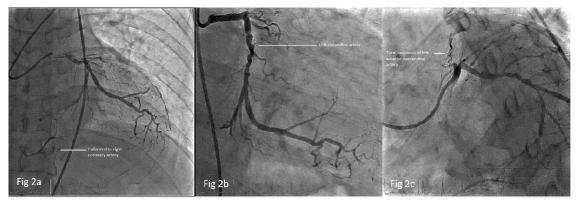

Fig. 2 (a-c). Coronary angiogram showed coronary artery subtotal occlusion of left anterior descending artery with collateral from left circumflex artery

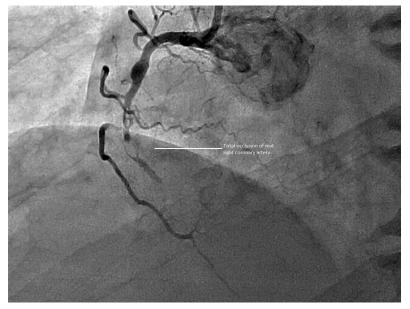

Fig. 3. Coronary angiogram showed total occlusion of mid right coronary artery

ECG recorded ventricular tachycardia (VT) (Fig. 1b). Cardiopulmonary resuscitation (CPR) initiated, and he required a total of ten-minutes CPR, three-cycles of electrical defibrillation (biphasic 200 joules) and 1mg of intravenous adrenaline before the return of spontaneous circulation. Subsequent ECG showed STelevation V1 - V3 (Fig. 1c) and treated as Acute Anterior ST-Elevation Myocardial Infarction (MI). His coronary angiogram showed chronic total occlusion of mid-left-anterior-descending (LAD) artery and mild right-coronary-artery (RCA) with collateral from stenosis recessive circumflex-artery to both LAD (Fig. 2a-2c) and RCA (Fig. 3). Cardiac-magnetic-resonanceimaging showed MI of LAD and RCA territories with viable tissue. He was extubated well and planned for coronary-artery-bypass-graft.

3. DISCUSSION

In more than six decades, exercise stress test had been used widely for multiple indication which include detection of coronary artery disease (CAD); evaluation of anatomical and functional severity of CAD; evaluation of physical capacity and effort tolerance; evaluation of exercise-related symptoms; assessment of chronotropic competence, arrhythmias, and response to implanted device therapy and assessment of the response to medical interventions [4]. Among all, risk stratification of known or possible CAD remained one of the most common reasons for EST [5].

Throughout the years, many international professional guidelines clearly stated the set-up requirement of exercise stress testing lab, indication and contraindication, termination criteria of EST in order to safeguard the patient [3,4,6]. Although EST remained as a safe procedure in both young and elderly patient, however, vigorous physical activity can also transiently and acutely increase the risk of sudden cardiac death and acute myocardial infarction in susceptible individuals [6,7].

It is essential to identify patients with high shortterm risk of death or nonfatal MI in a patient with unstable angina before EST. The presence of accelerating tempo of ischemic symptoms in preceding 48 hours; prolonged ongoing (>20 minutes) rest pain; pulmonary oedema related to ischemia, new or worsening mitral regurgitation murmur, S₃ or new or worsening lung crepitation, hypotension, bradycardia, tachycardia, age more than 75 years; angina at rest with transient STsegment changes more than 0.05 mV, new or presumed new bundle-branch block, sustained ventricular tachycardia and markedly elevation cardiac enzyme are all features suggestive of high risk of death or nonfatal MI [8]. This group of patients likely will be benefit from early invasive coronary intervention rather than undergoing stress study due to the possible risk.

In recent years, EST had reform from direct physicians supervised procedure to trained medical health care professionals (e.g. Nurses, physician assistants or exercise physiologist) leaded test [3]. Although complication rates of EST were reported to be low, it remained important in careful patient selection and strict in observing the contraindication and termination criteria of EST. International guidelines also stressed the importance of well-trained of professional conducting the EST in recognising significant changes in rhythm, repolarisation on the ECG and in advanced CPR [2,4].

4. CONCLUSION

This case stressed the importance of identifying the cohort of patient with high-risk feature before EST, along with proper consent, an appropriate level of supervision by trained personnel and a well-equipped EST lab that able to provide immediate cardiac resuscitation measures during EST study.

CONSENT

As per international standard or university standard, patient's consent has been collected and preserved by the authors.

ETHICAL APPROVAL

It is not applicable.

ACKNOWLEDGEMENTS

The authors would like to thank the Director General of Health Malaysia for permission to publish this paper.

COMPETING INTERESTS

Author has declared that no competing interests exist.

REFERENCES

 Ministry of Health, Malaysia. Clinical Practice Guidelines of Stable Coronary Artery Disease 2nd edition; 2018.

Available:https://www.malaysianheart.org/fi les/5c4af5c125dd9.pdf

[Accessed 4th October 2019]

- Montalescot G, Sechtem U, Achenbach S, et al. ESC guidelines on the management of stable coronary artery disease: The task force on the management of stable coronary artery disease of the European Society of Cardiology. Eur Heart J. 2013; 34:2949-3003.
- 3. Myers J, Arena R, Franklin B, et al. Recommendations for clinical exercise laboratories: A scientific statement from the american heart association. Circulation. 2009;119:3144.
- 4. Fletcher GF, Ades PA, Kligfield P, et al. Exercise standards for testing and training: A scientific statement from the American Heart Association. Circulation. 2013;128: 873.
- Al-Mallah MH, Keteyian SJ, Brawner CA, Whelton S, Blaha MJ. Rationale and design of the Henry Ford Exercise Testing

Project (the FIT project). Clin Cardiol. 2014;37(8):456–461.

- Marcadet DM, Pavy B, Bosser G, et al. French Society of Cardiology guidelines on exercise tests (part 1): Methods and interpretation. Arch Cardiovasc Dis. 2018,111:782-90
- 7. Thompson, PD, Franklin, BA, Balady, et al. American heart association council on nutrition, physical activity and metabolism; American Heart Association Council on Clinical Cardiology; American College of Sports Medicine. Exercise and acute cardiovascular events. Placing the risk into perspective: a scientific statement from the American Heart Association Council on Nutrition, Physical activity, and Metabolism and the Council on Clinical Cardiology. Circulation. 2007;115:2358–2368.
- 8. Braunwald E, Antman EM, Beasley JW, et al. ACC/AHA auidelines for the management of patients with unstable angina and non-ST-segment elevation myocardial infarction. A report of the American College of Cardiology/American Heart Association Task Force on Practice Guidelines (Committee the on Management of Patients with Unstable Angina), J Am Coll Cardiol, 2000:36:970-1062.

© 2020 Kim; This is an Open Access article distributed under the terms of the Creative Commons Attribution License (http://creativecommons.org/licenses/by/4.0), which permits unrestricted use, distribution, and reproduction in any medium, provided the original work is properly cited.

Peer-review history: The peer review history for this paper can be accessed here: http://www.sdiarticle4.com/review-history/53366