



A Case Report of Primary Hepatosplenic Tuberculosis in an Immuno Competent Adult

**T. Adiou^a, I. Radouane^{a*}, S. Ouahid^a, H. Igourman^a, S. Berrag^a
and M. Tamzaouere^a**

^a *Department of Gastroenterology I, Military Hospital, Mohamed V University of Rabat, Morocco.*

Authors' contributions

This work was carried out in collaboration among all authors. All authors read and approved the final manuscript.

Article Information

Open Peer Review History:

This journal follows the Advanced Open Peer Review policy. Identity of the Reviewers, Editor(s) and additional Reviewers, peer review comments, different versions of the manuscript, comments of the editors, etc are available here: <https://www.sdiarticle5.com/review-history/89356>

Case Study

Received 05 May 2022
Accepted 13 July 2022
Published 19 July 2022

ABSTRACT

Primary hepatosplenic tuberculosis is a rare disease, even in endemic areas the diagnosis can be challenging, as it can mimic other infections or neoplastic causes. We describe a rare case of a 50-year-old man with no medical history presented to our unit for exploration of weight loss and chronic abdominal pain. A contrast-enhanced CT scan of the abdomen showed multiple hypodense hepatics and splenic nodules, not enhanced after injection of the contrast; the liver is infiltrated with irregular edges and perfusion disturbances, giving an encephalic appearance. The histological examination of an ultrasound-guided percutaneous liver biopsy showed an epithelio-gigantocellular granuloma without caseating necrosis. However, the PCR test and the Quantiferon-TB Gold test returned positive. The patient was treated with quadruple therapy (ethambutol, rifampicin, isoniazid and pyrazinamide) for two months, then rifampicin and isoniazid for seven months. At the six-month follow-up after stopping treatment, the patient was asymptomatic, and the hepatosplenic lesions had disappeared on a follow-up CT scan.

Conclusion: Hepatosplenic tuberculosis is possible in a suggestive clinical and epidemiological context, even in an immunocompetent adult.

Keywords: *Tuberculosis; hepatosplenic; immunocompetent; treatment; follow-up CT scan.*

1. INTRODUCTION

“Primary hepatosplenic tuberculosis (TB) is a rare form of extra-pulmonary TB, even in countries with high endemic tuberculosis. It is usually a disseminated disease associated with miliary tuberculosis, one of the most characteristic manifestations of the infection” [1].

“However, due to the increasing incidence of pulmonary TB, clinicians should be aware of the possibility of tuberculosis infection in all patients with unresolved hepatic nodules [2], especially in areas of high prevalence, such as Morocco”.

We describe a rare case of hepatosplenic TB in an immunocompetent adult without evidence of pulmonary involvement.

2. CASE REPORT

A 50-year-old man presented to the gastroenterology unit for exploration of weight loss and weakness. The symptoms had started three months previously with asthenia associated with non-specific, intermittent and chronic abdominal pain, evolving in a context of weight loss of 15 kg and apyrexia without night sweats, anorexia or cough. The patient did not have a history of a specific pathology, has no known contacts with active TB or personal history of tuberculosis, and has no other digestive complaints.

Clinical examination revealed a conscious man with a temperature of 37.5 C, and a body mass index of 17.97 kg / m². The abdominal examination revealed no tenderness or ascites and no hepatosplenomegaly. The lymph node areas were normal.

Laboratory analyses revealed inflammatory syndrome and lymphopenia. A contrast-enhanced CT (computed tomographic) scan of the abdomen showed multiple hypodense hepatics and splenic nodules, not enhanced after injection of the contrast; the liver is infiltrated and irregularities and perfusion disturbances giving an encephalic appearance (Fig. 1). An infectious or neoplastic cause was suspected.

Liver enzymes, prothrombin levels, albuminemia, protein electrophoresis, and alpha-fetal protein were normal. The viral serologies (HVB, HVC) and the HIV serology returned negative.

In order to establish a final diagnosis, an ultrasound-guided percutaneous liver biopsy was performed. The histological examination showed an epithelio-gigantocellular granuloma without caseous necrosis (Fig. 2). Direct examination by Ziehl Neelsen stain and culture of liver tissue were negative; however, the PCR test and the Quantiferon-TB Gold test came back positive.

In order to search for other localizations of the infection, the test for Koch bacillus (BK) in sputum, gastric tube fluid and urine were negative, and the chest X-ray film was normal.

The patient was treated by quadruple therapy (ethambutol, rifampicin, isoniazid and pyrazinamide) for two months, then rifampicin and isoniazid for seven months, the protocol used in our country for a hepatosplenic tuberculosis infection. The evolution was marked by the rapid improvement of the general condition, regaining weight, and the disappearance of the inflammatory syndrome and abdominal pain. Six months after stopping treatment, the splenic and hepatic lesions had disappeared on a follow-up CT scan.

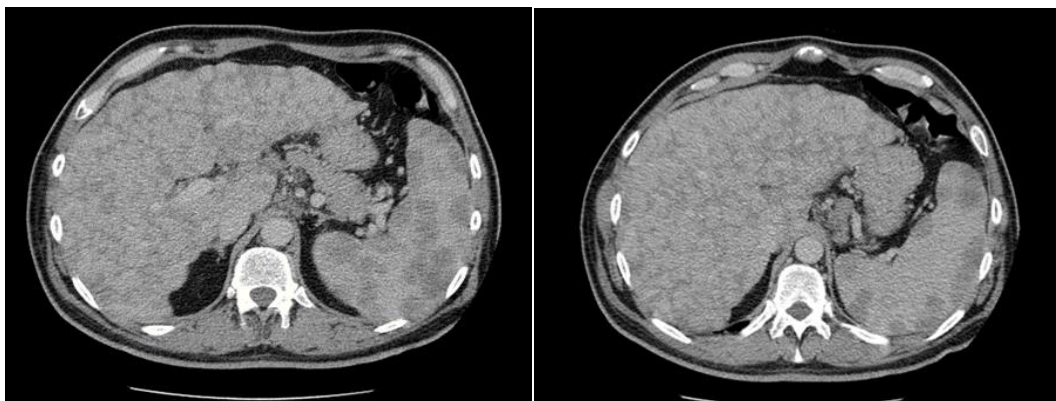

Fig. 1. Computed Tomography scan of the abdomen showing multiple small low-density lesions in the liver and spleen

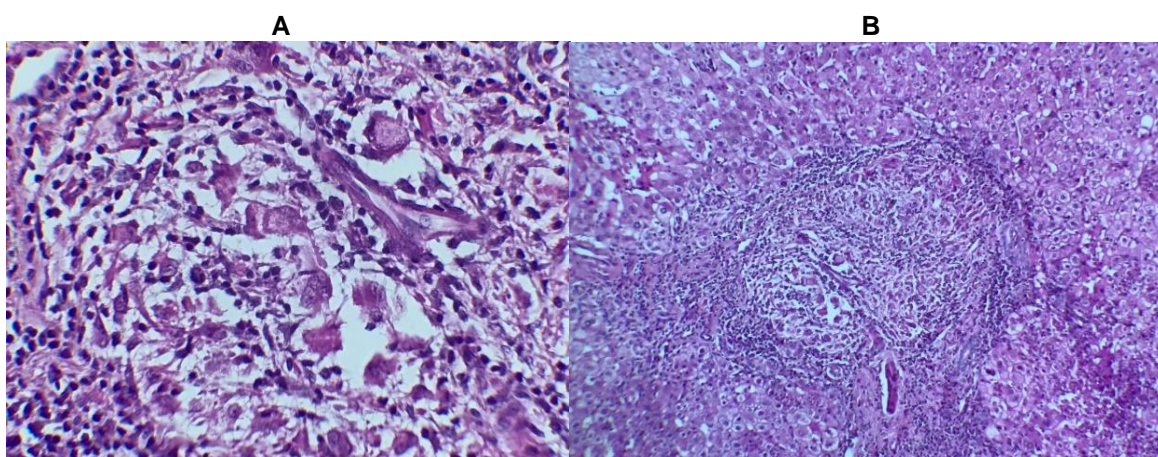

Fig. 2. Liver tissue showing granulomatous reaction: A: hematoxylin-eosin (HE) , Original magnification x400 epithelioid granuloma with Langerhan's giant cells without caseating necrosis, B : HE, original magnification x100) epithelioid granuloma with surrounding rim of lymphocytes and fibroblasts

3. DISCUSSION

"Tuberculosis involves the liver and spleen mainly in association with miliary lung tuberculosis through the hematogenous spread, though the spread may also occur from the gastrointestinal tract through the portal vein" [3]. "In 1990, REED and Al described three morphological types of hepatic tuberculosis: miliary tuberculosis of the liver associated with generalized miliary tuberculosis, primary miliary tuberculosis of the liver, and primary tuberculoma or abscess of the liver" [4]. Levine and alhad added to this classification two other : pulmonary tuberculosis with liver involvement and tuberculous cholangitis [5]. Case reports of primary hepatosplenic TB in which pathologic examinations have been carried out are rare. In our case, a final diagnosis of primary hepatosplenic TB was done, as there were no other identified TB locations.

"According to the existing literature, symptoms associated with hepatic or splenic tuberculosis are non-specific and can include fever, anorexia and weight loss. However, it may be found incidentally in patients with various clinical settings, such as a palpable mass and abdominal pain" [6,7].

"Radiological findings of hepatic tuberculosis are not specific, although multiple hypodense lesions have been described on CT scans in cases of macronodular tuberculoma of the liver" [8]. "CT scan findings of splenic tuberculosis have also been described: regular hypodense lesions,

irregular isodense lesions (abscess) and calcifications" [9].

The differential diagnosis will be made with lymphoproliferative disorder, metastasis and another granulomatous disease like sarcoidosis and fungal infection. "Diagnosis is based on histology through biopsy with a fine needle of the most accessible lesions. Epithelioid granuloma and giant cells are found in 80- 100 % of cases, with caseous necrosis in 30-83 % of cases or acid-fast bacilli (AFB) in 59% of cases" [10]. PCR technique detecting Mycobacterium tuberculosis may help the diagnosis. In our case, the PCR test helped establish the final diagnosis and came positive on the tissue specimen.

Hepatosplenic tuberculosis treatment includes the standard four-drug regimens with rifampicin, isoniazid, ethambutol and pyrazinamide, similar to any other extra-pulmonary locations , according to different protocols [11]. Our patient was successfully treated with the quadruple therapy for 2 month then, followed by combination therapy (isoniazid, rifampicin) for seven months.

4. CONCLUSION

The diagnosis of abdominal TB represents a major challenge for clinicians because it simulates many diseases, making diagnosis difficult. However, we must be aware of the possibility of hepatosplenic tuberculosis in a suggestive clinical and epidemiological context, even in an immunocompetent adult. Radiological

imaging is not specific, and liver biopsy and PCR tests are always necessary.

CONSENT

Informed consent was obtained from the patient for publication of this case report and any accompanying images.

ETHICAL APPROVAL

This work was performed following the code of ethics under the supervision of our institution's medical and ethics committee.

COMPETING INTERESTS

Authors have declared that no competing interests exist.

REFERENCES

1. Leader SA. Tuberculosis of the liver and gall bladder with abscess formation: a review and case report. *Ann Intern Med.* 1952;37:594–606.
2. Chen HC, Chao YC, Shyu RY, et al. Isolated tuberculous liver abscesses with multiple hypoechoic masses on ultrasound. *Liver Int.* 2003;23:346–50.
3. Leder RA, Low VHS. Tuberculosis of the abdomen. *Radiol Clin North Am.* 1995;33:691–705.
4. Reed DH, Nash AF, Valabhji P. Radiological diagnosis and management of a solitary tuberculous hepatic abscess. *Br J Radiol.* 1990;63:902-904.
5. Levine C. Primary macronodular hepatic tuberculosis: US and CT appearances, *Gastrointest Radiol.* 1990;15:307-309.
6. Ham HJ, Park EB. Tuberculous cyst of the liver, a case report. *Korean J Gastroenterol.* 1984;16:329-339.
7. Moon W, Choi MS, Lee JH, Ryu MK, Lee SS, Kang WT, et al. A case of primary solitary tuberculoma of the liver treated with antituberculosis chemotherapy and surgical excision. *Korean J Med.* 2001; 61(10):77-81.
8. Shin YM. Hepatic tuberculosis presenting as a large liver mass. *Korean J Hepatol.* 2010;16:197-200.
9. Kawamori Y, Matsui O, Kitagawa K, Kadoya M, Takashima T, Yamahana T. Macronodular tuberculoma of the liver: CT and MR findings. *AJR Am J Roentgenol.* 1992;158:311-313.
10. Essop AR, Posen JA, Hodgkinson JH, Segal I. Tuberculosis hepatitis: A clinical review of 96 cases. *Q J Med* 1984;53: 465-477.
11. Spiegel CT, Tuazon CU. Tuberculous liver abscess. *Tubercle* 1984;65:127-131.
11. Puri AS, Nayyar AK, Vij JC. Hepatic tuberculosis. *Indian J Tuberc.* 1994;41: 131-4.

© 2022 Adioui et al.; This is an Open Access article distributed under the terms of the Creative Commons Attribution License (<http://creativecommons.org/licenses/by/4.0>), which permits unrestricted use, distribution, and reproduction in any medium, provided the original work is properly cited.

Peer-review history:
The peer review history for this paper can be accessed here:
<https://www.sdiarticle5.com/review-history/89356>